MP Debray

Homme, 44 ans

Découverte radiologique fortuite













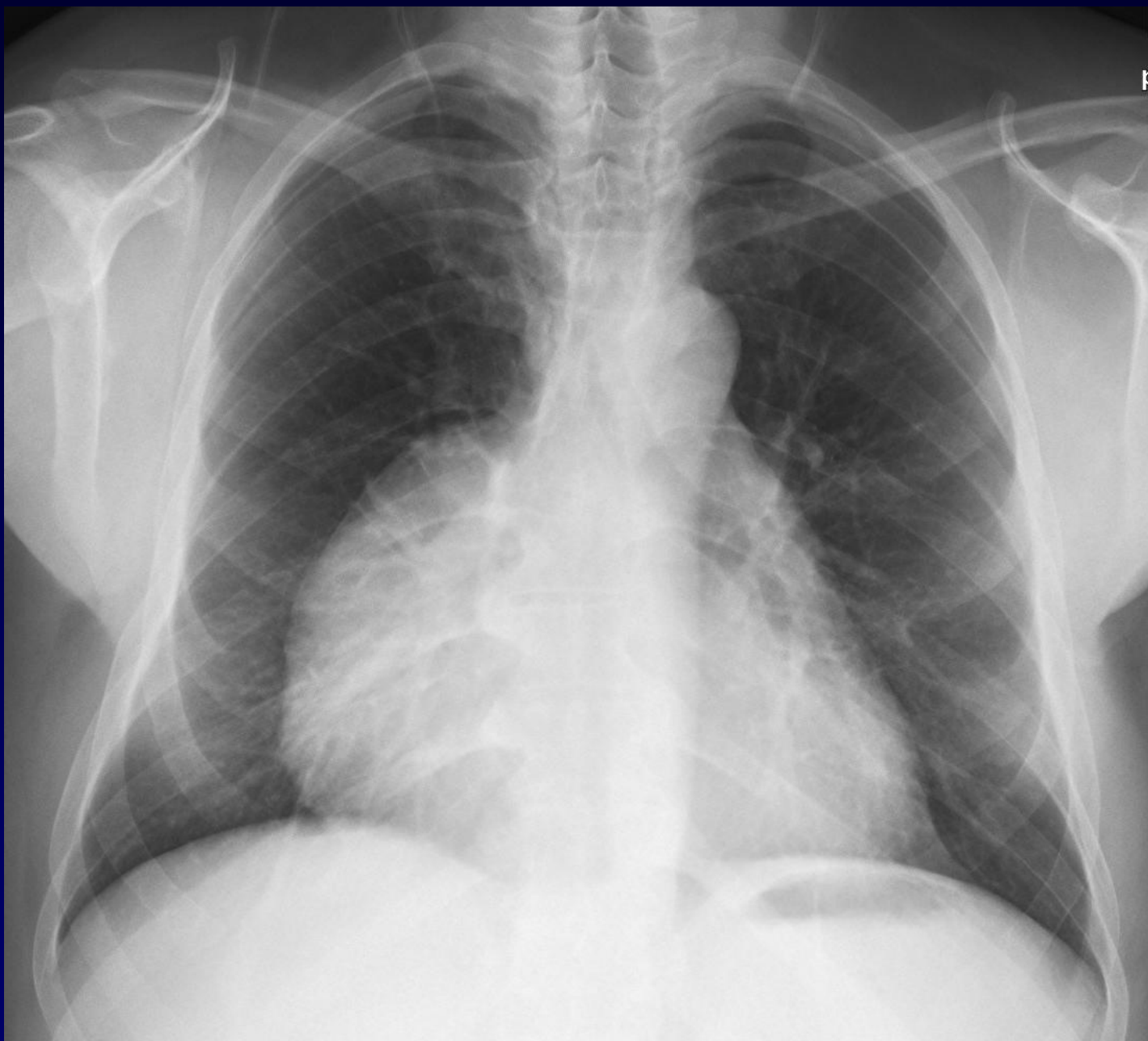

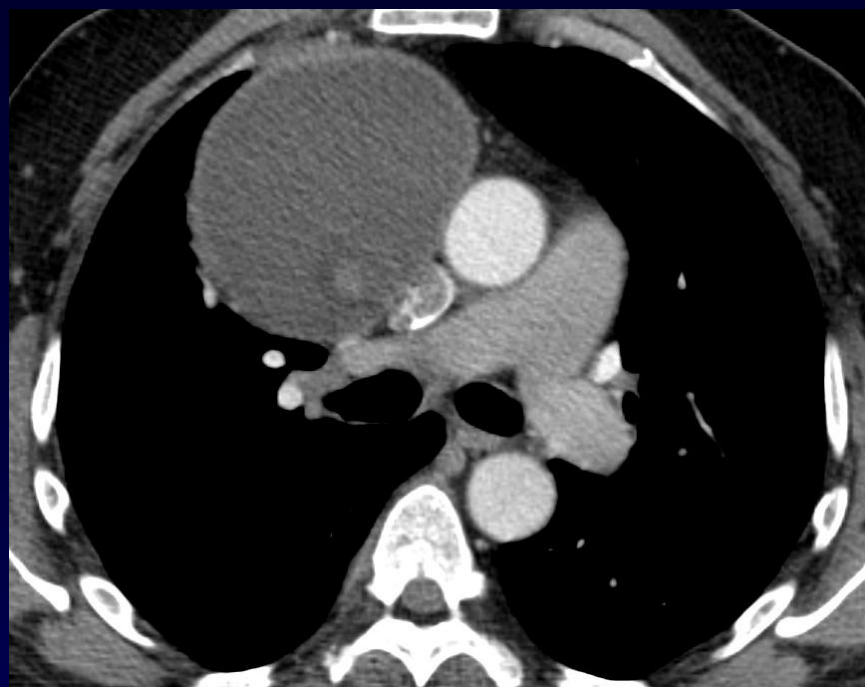

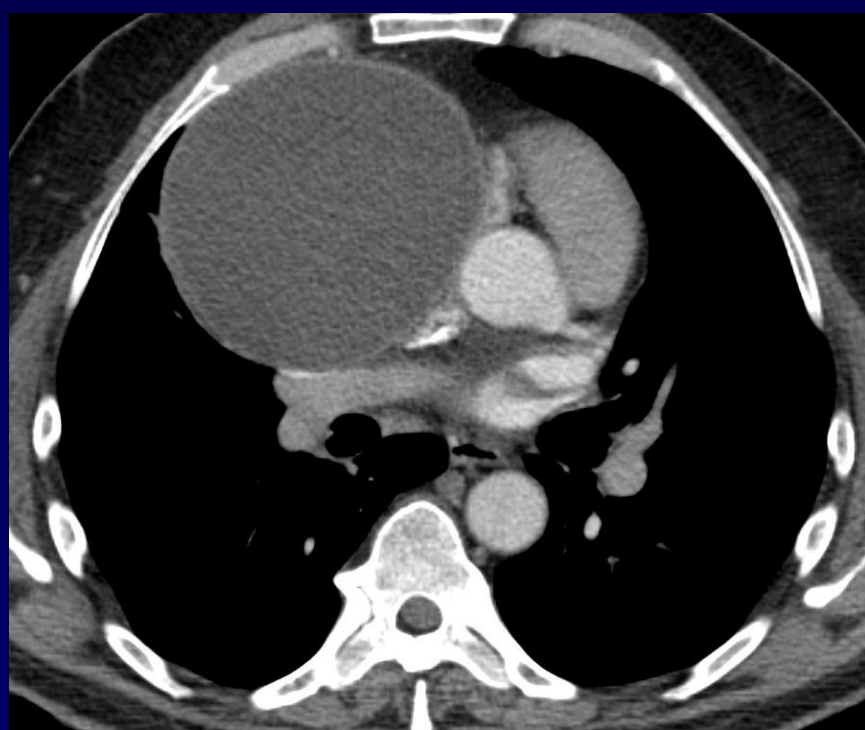

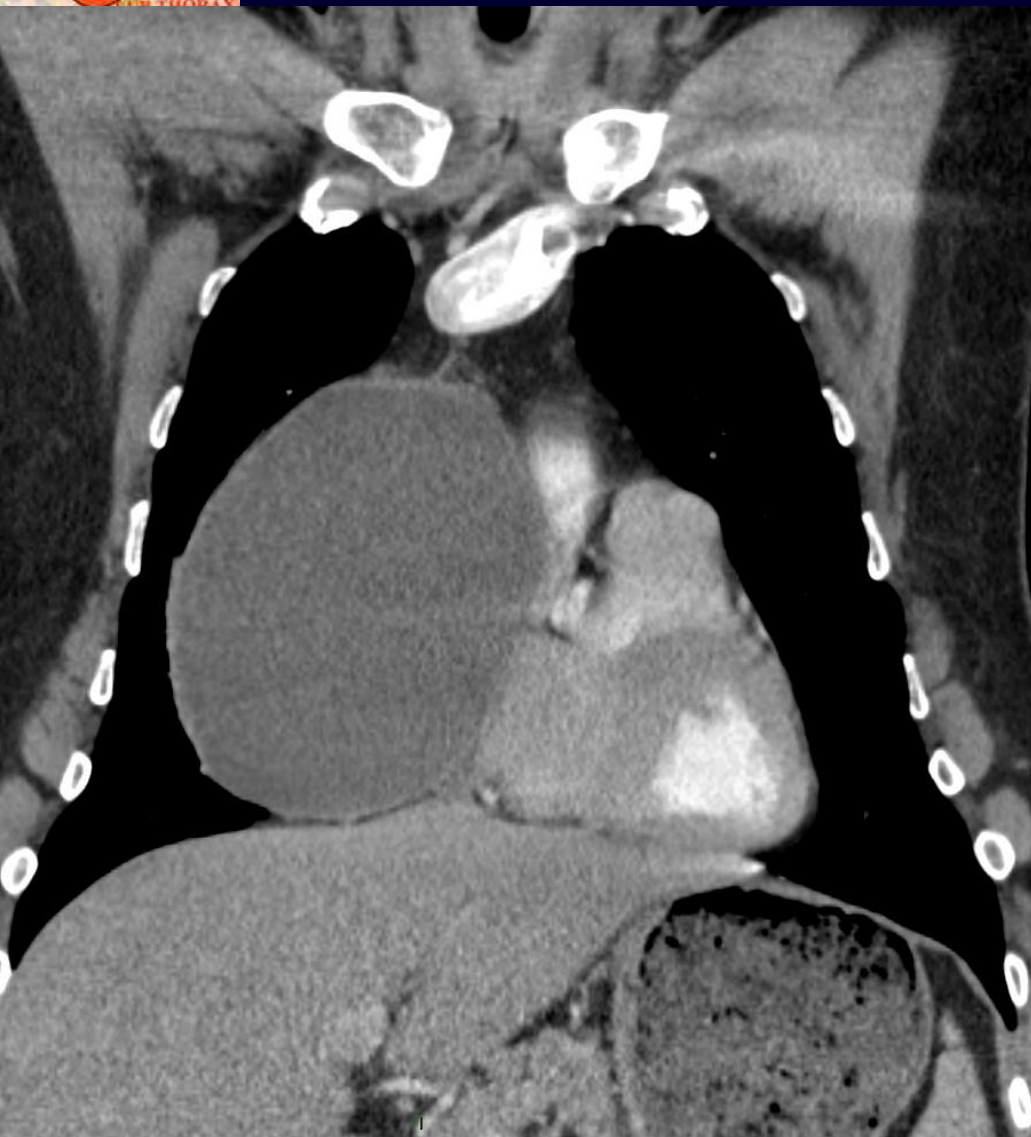

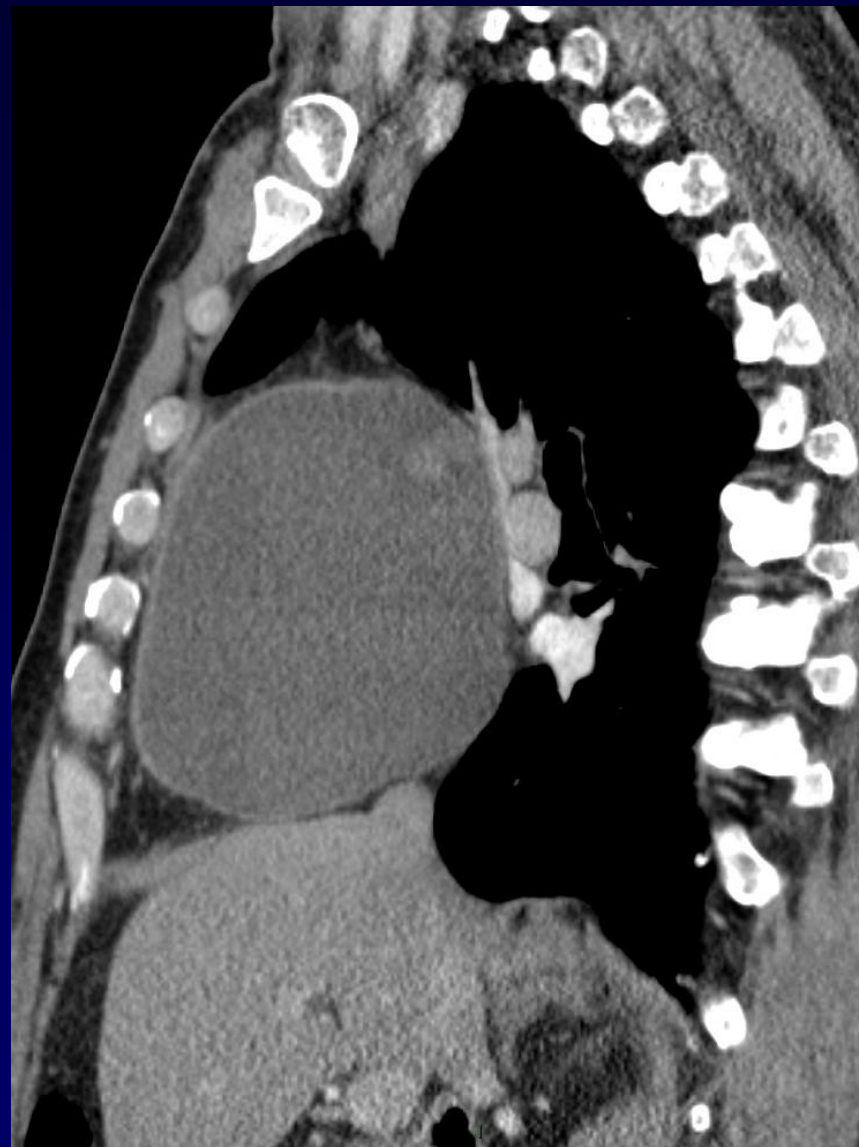

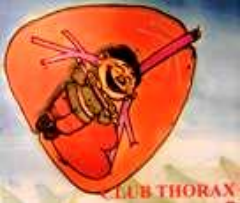

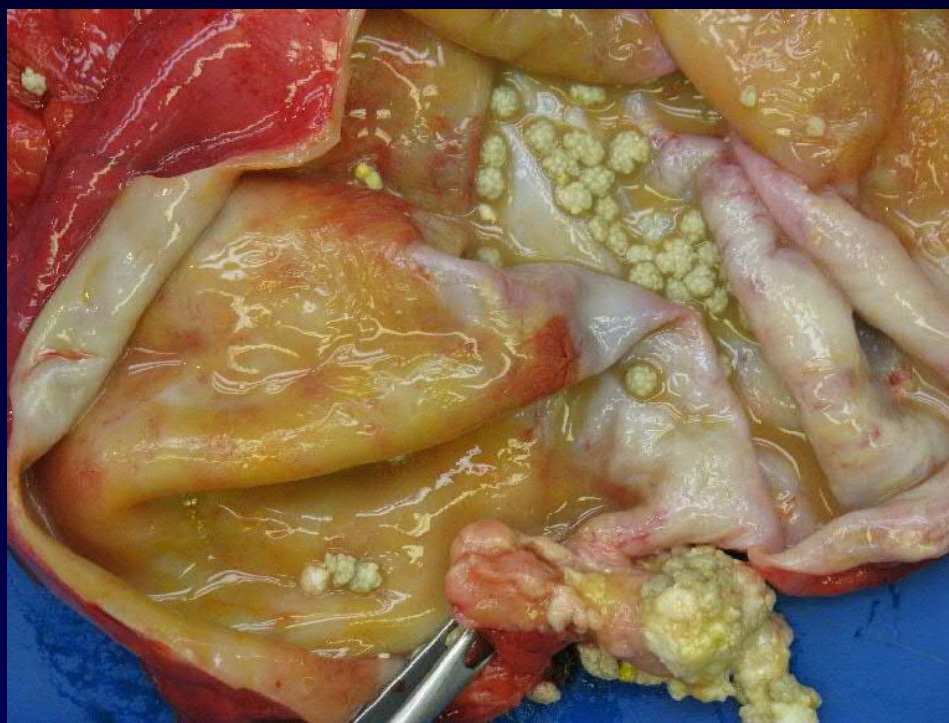

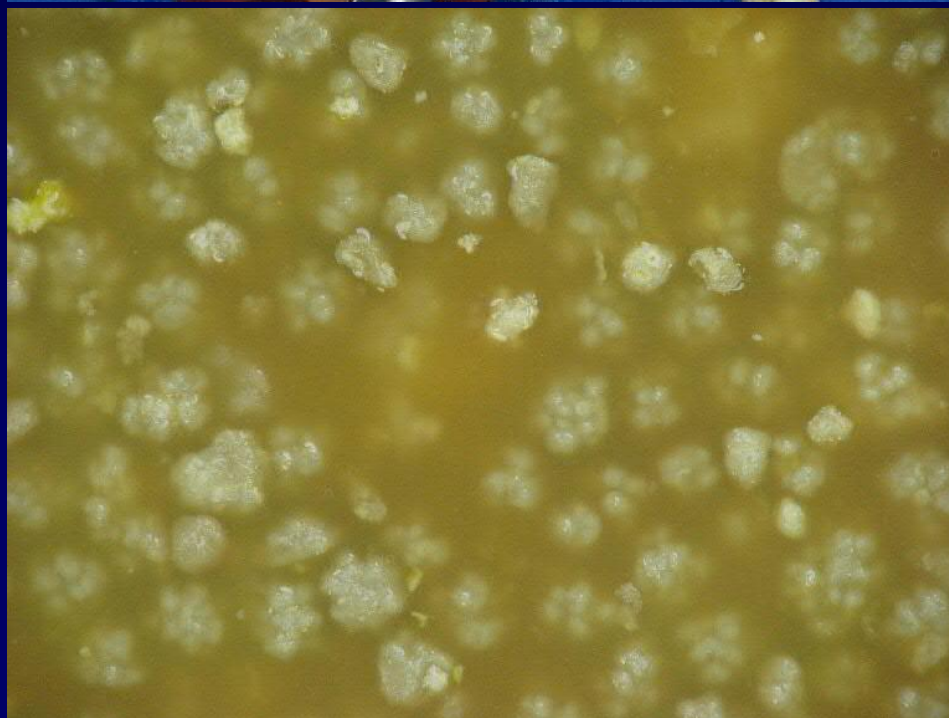

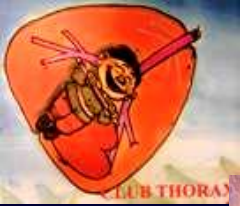

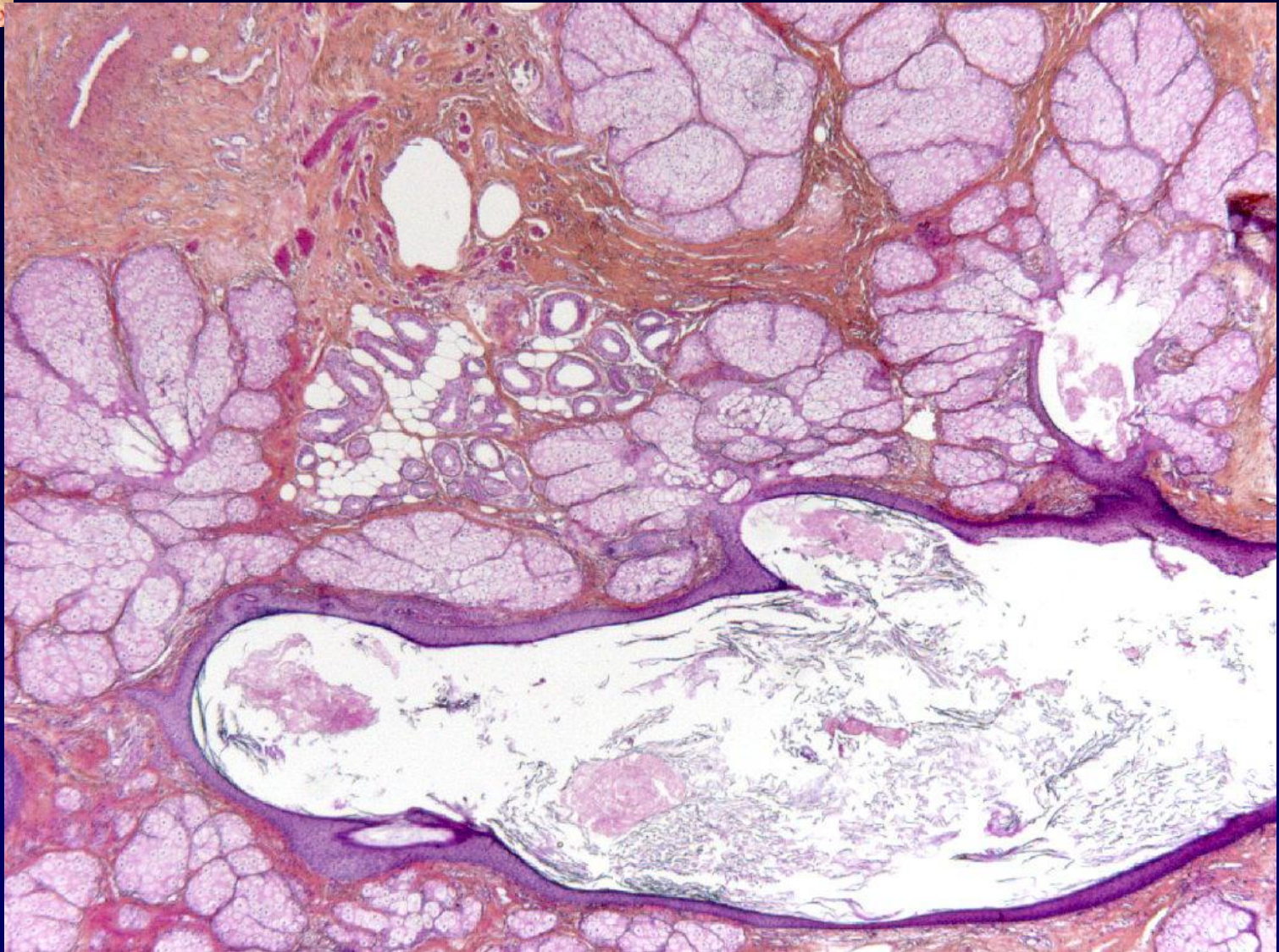

Diagnostic ?



Diagnostic

Tératome mature